







#### Case discussion Lat UKA

Prof. Sébastien LUSTIG MD, PhD.

#### Orthopaedic Department

Lyon Croix Rousse University Hospital,

#### **FRANCE**

















### Patient 1

59y old lady Left knee pain (lateral) Lat ME 23 years ago

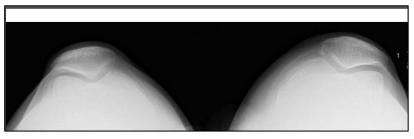

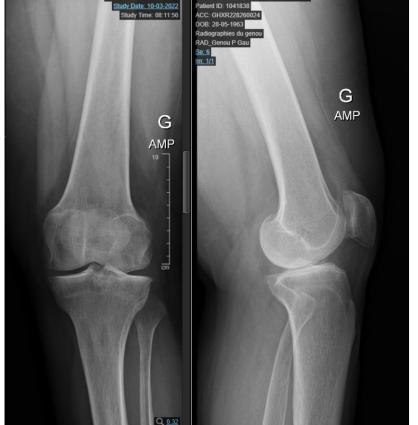

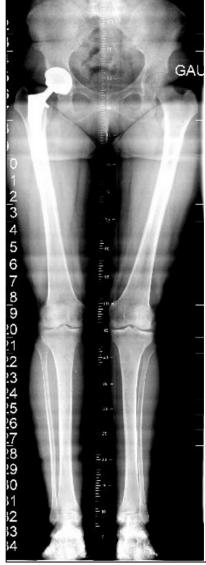

















### Patient 1

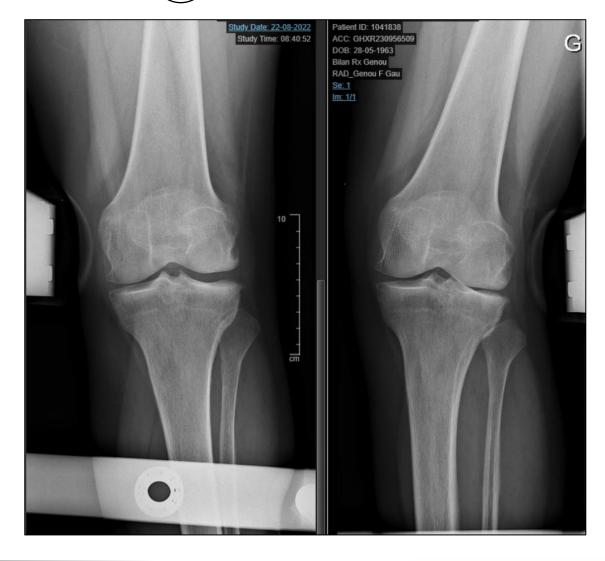

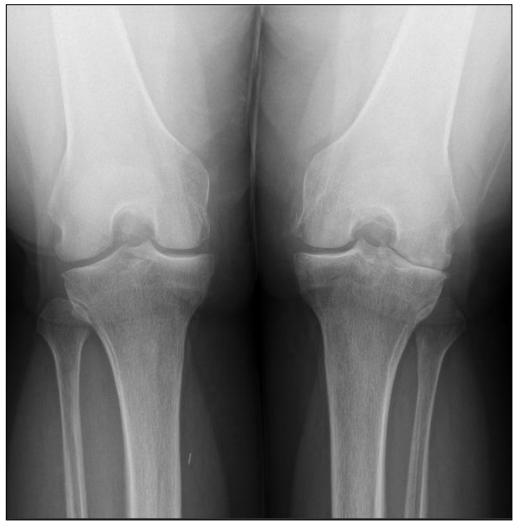

















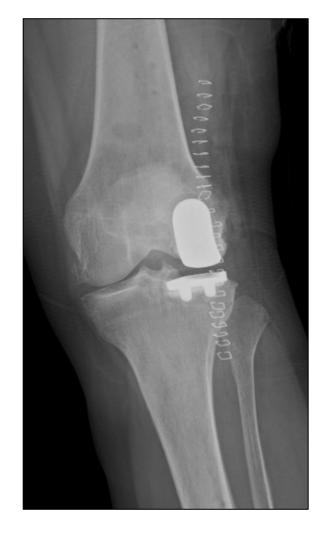

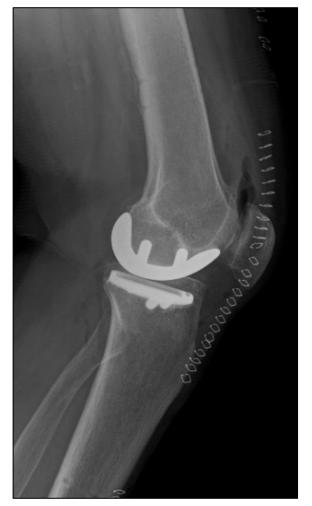

















### Patient (2)

57 years old ACLR (synthetic graft) 25y ago Lat ME

Lat knee pain Instability

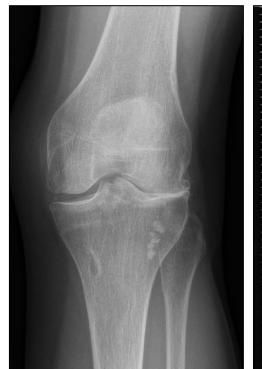

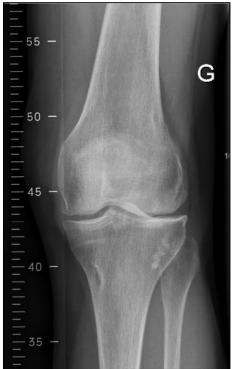

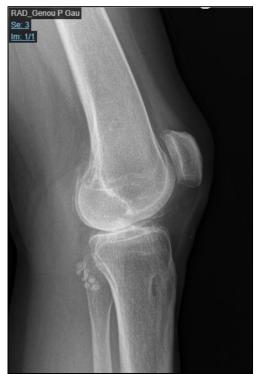

















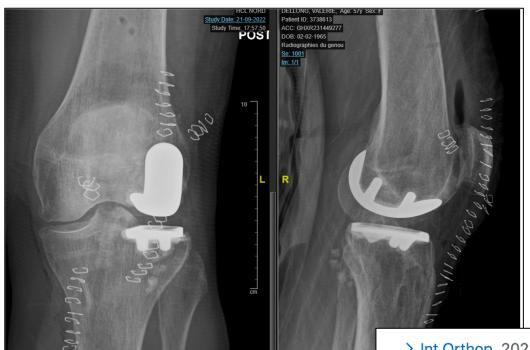

> Int Orthop. 2022 Aug 13. doi: 10.1007/s00264-022-05544-5. Online ahead of print.

Is combined robotically assisted unicompartmental knee arthroplasty and anterior cruciate ligament reconstruction a good solution for the young arthritic knee?

Constant Foissey <sup>1</sup>, Cécile Batailler <sup>2</sup>, Jobe Shatrov <sup>3</sup>, Elvire Servien <sup>2</sup> <sup>4</sup>, Sébastien Lustig <sup>2</sup> <sup>5</sup>























#### **ACL** Reconstruction

+

Medial unicompartmental knee arthroplasty with MAKO assistance

Pr Lustig / Dr Foissey / Dr Mesnard / MPS F.Olivier







#### Male 28ys old

RTA (Road Traffic Accident) involving a car, resulting in a left clavicle fracture and a closed spinotuberosity fracture of the right tibia.

Initial summary: Same day.

Follow-up at 1 month: Iliac graft and ORIF

Wound healing complications: Plate exposure.

**Scar revision at 3 months** without flap:

Positive cultures for *Staphylococcus aureus*. Treatment with Orbenin + Rifadin, followed by Ofloxacin + Rifampicin for 3 months.

















#### Patient 3

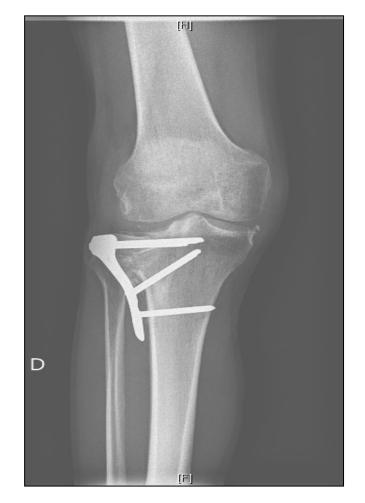

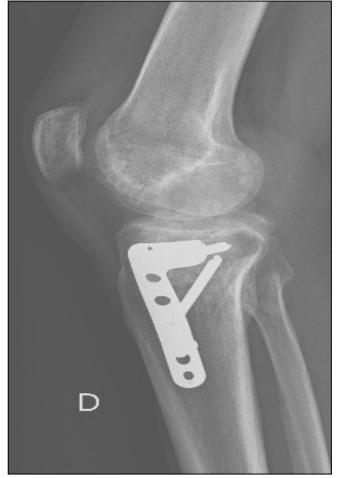

















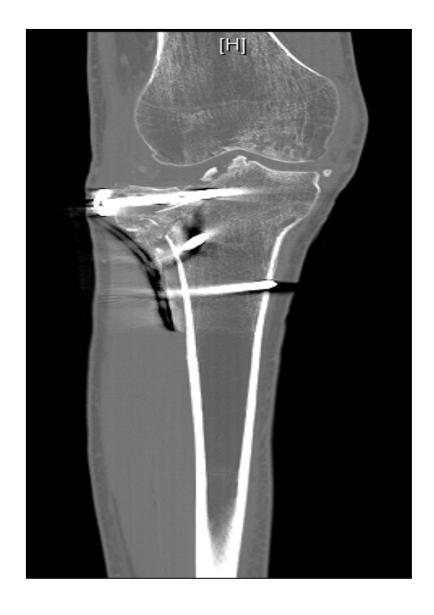

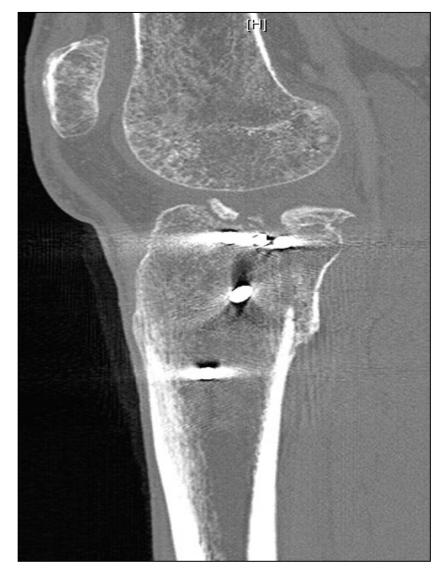

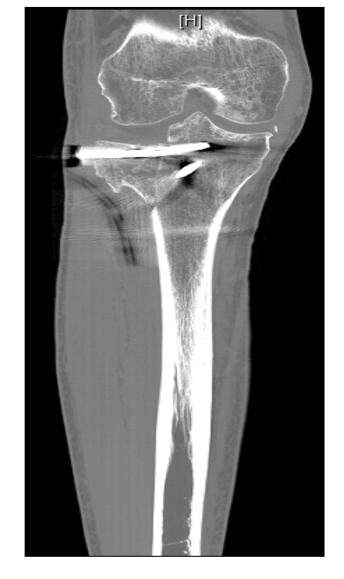

















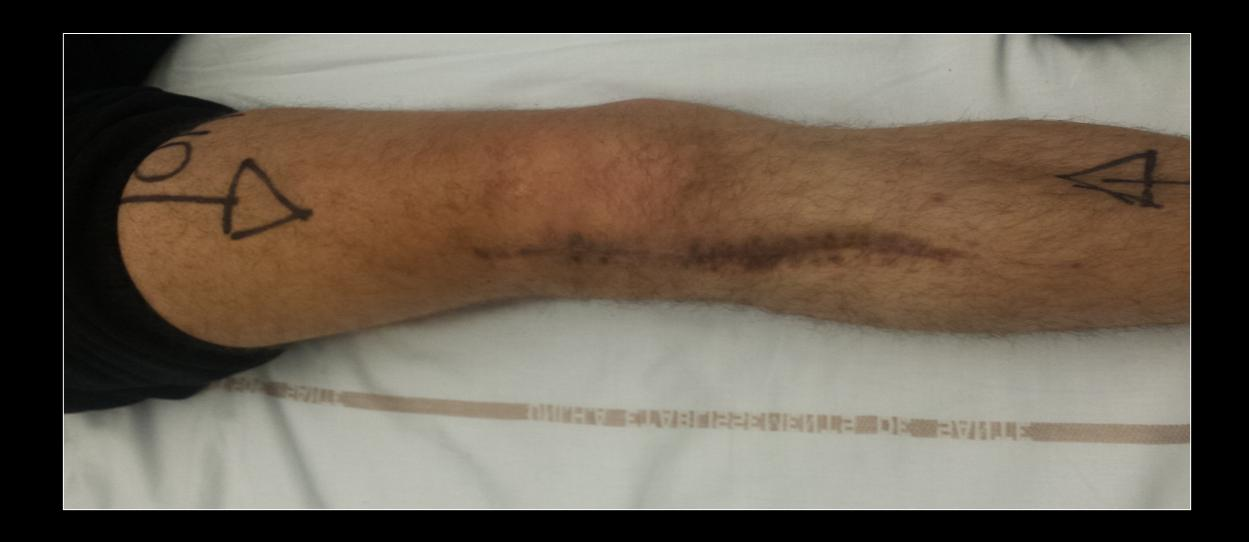

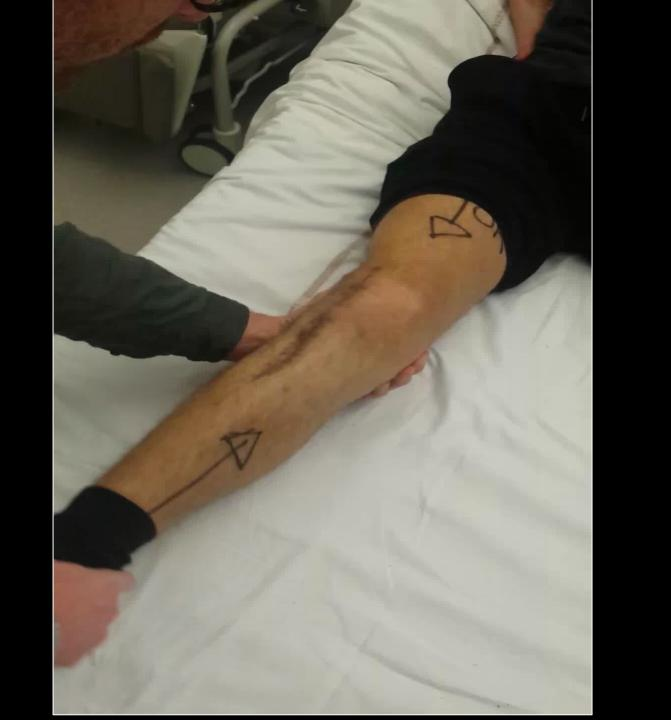

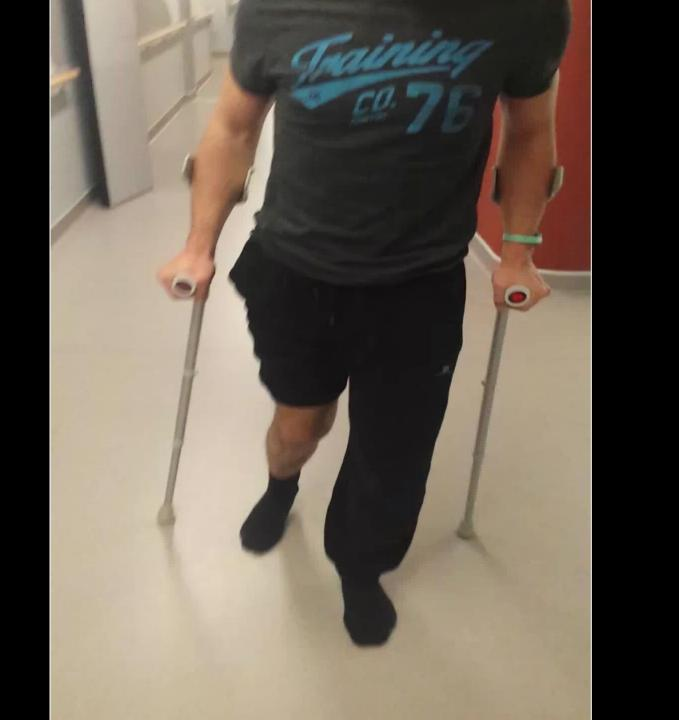

## Physical exam:

- Swelling ++
- Asymetrical Valgus (reducible)
- Mobility: 10-0-130
- Lachman Trillat hard endpoint

# Strategy?

## Surgery 10/2015

- Hardware removal
- Samples +++
- Post op ATB:
  - Vancomycine + Dalacine

Non WB

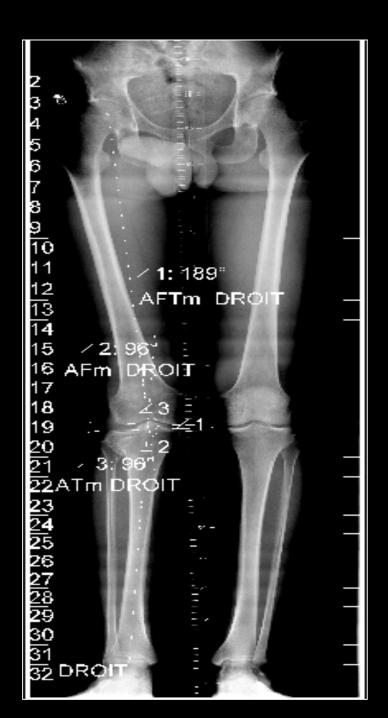

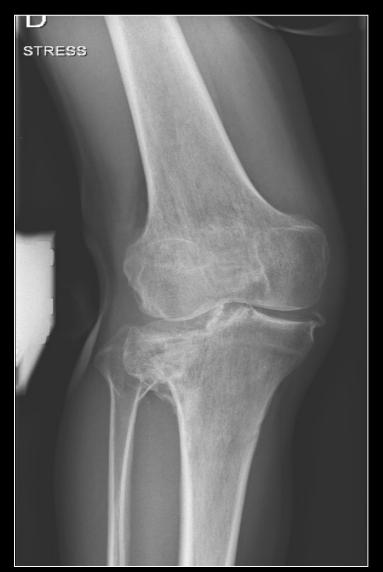

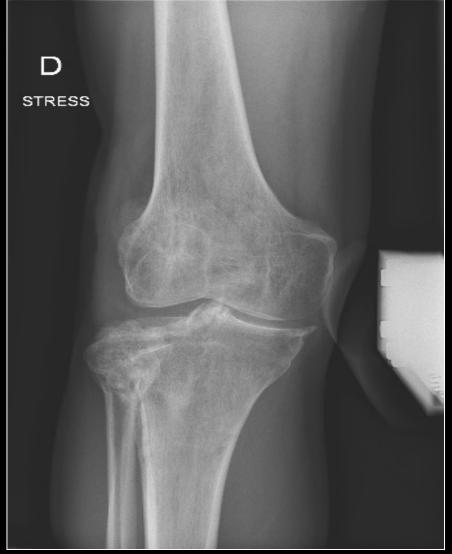

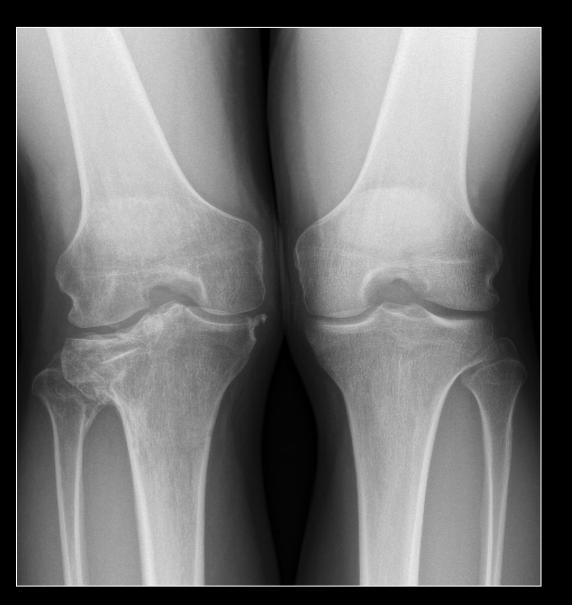

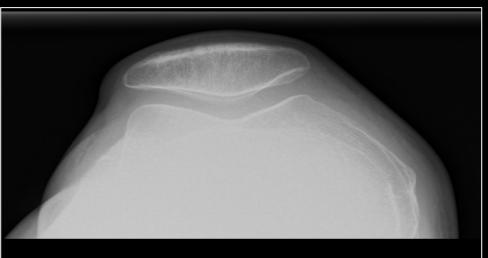

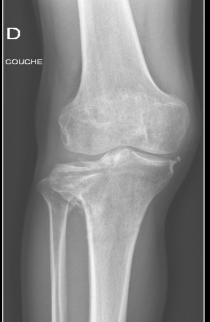

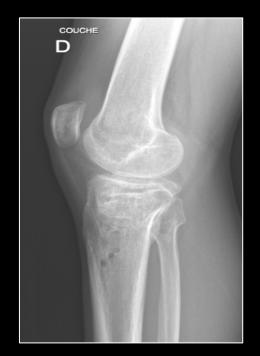

## CT Scan

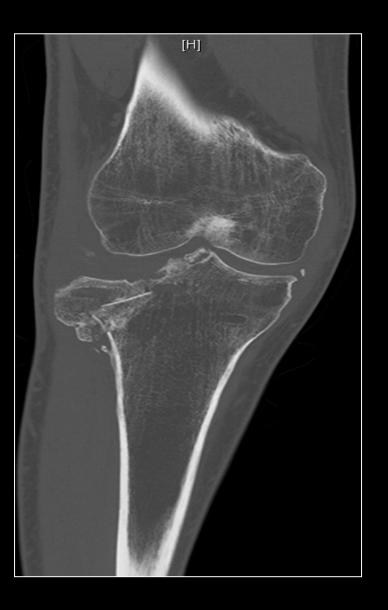

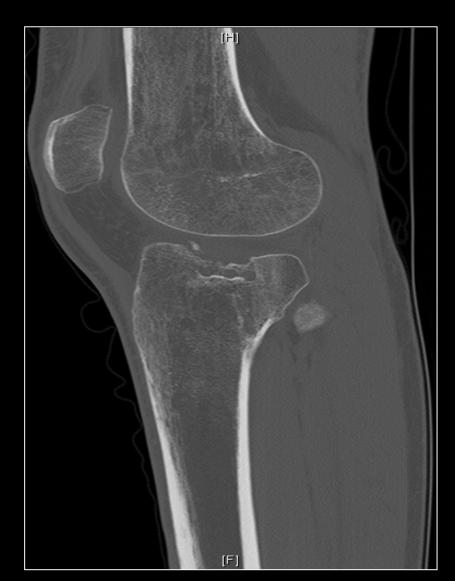

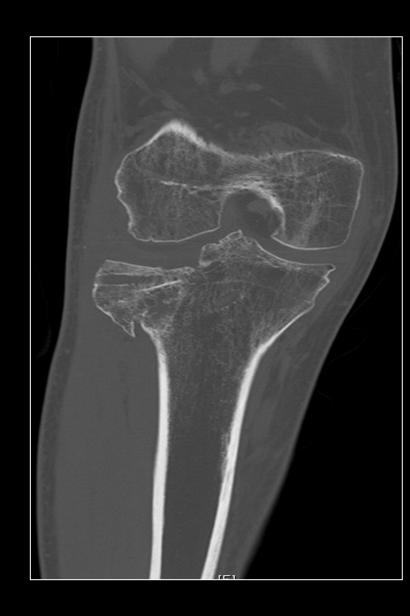

# MRI

ACL OK

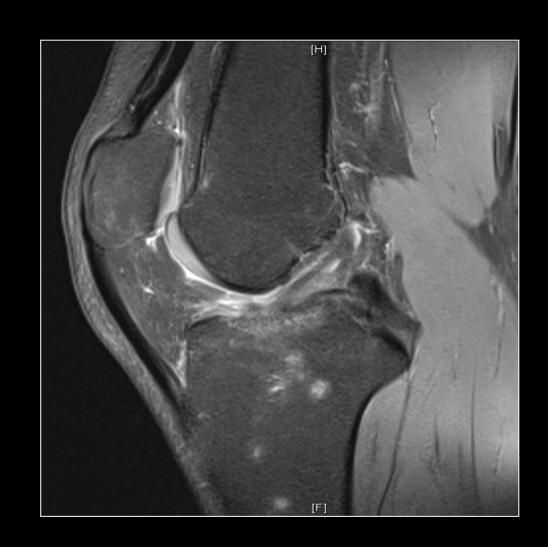

### Strategy?

- Additional exam ?
- Surgical options :
  - Allograft ?
  - HTO ?
  - Lat UKA ?
  - TKA ?
  - Arthrodesi ? (28 ys old)
- ATB ?

## Radiographie post opératoire

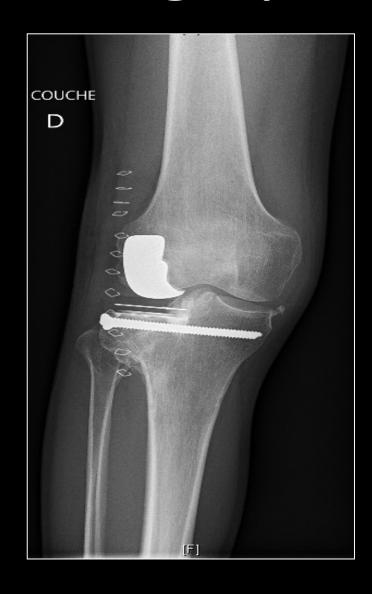

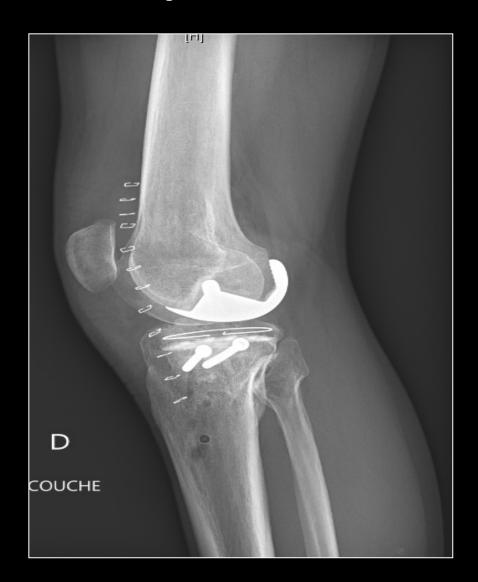

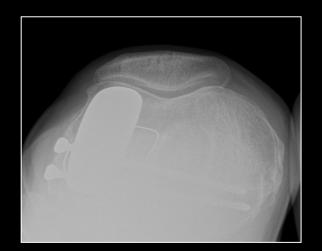

## Last FU (9ys FU – 37s old)

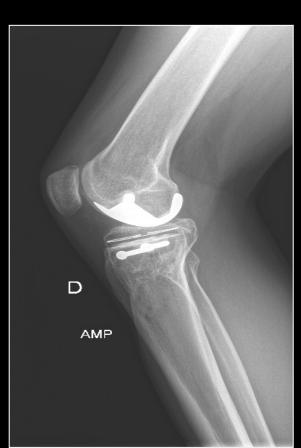

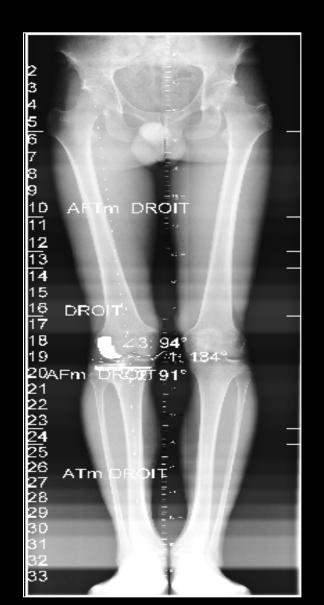

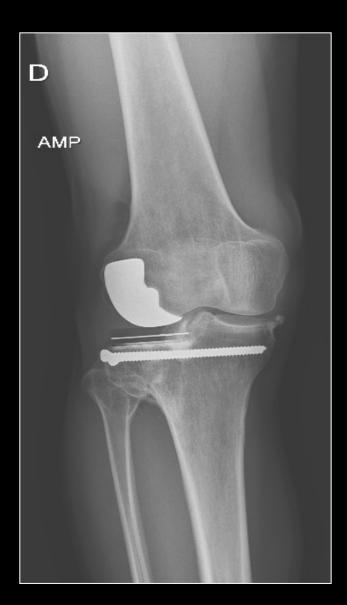

- 55 ys
- Orthopaedic surgeon
- Operated on by his partner 8 months ago

• 2 crutches, limping, pain everyday

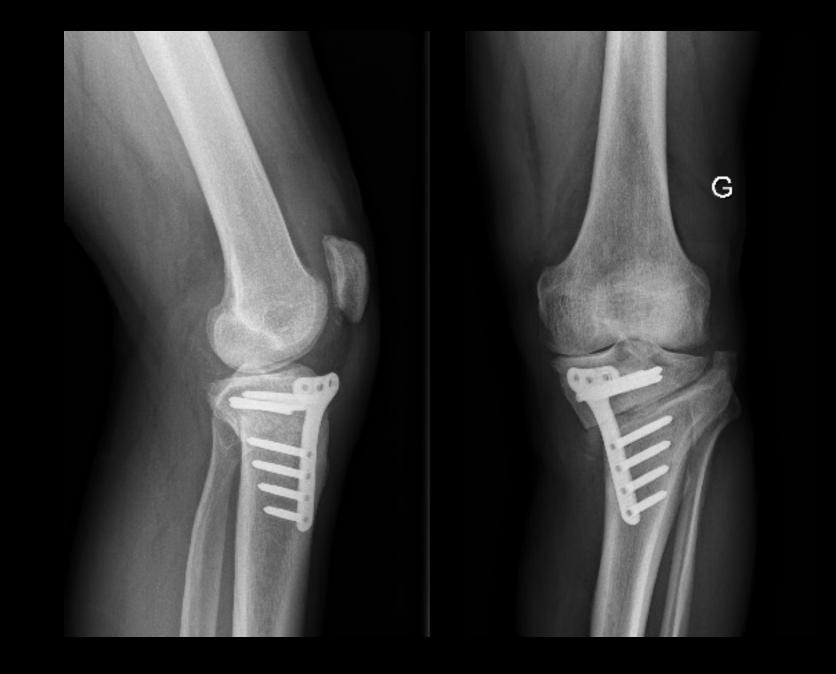

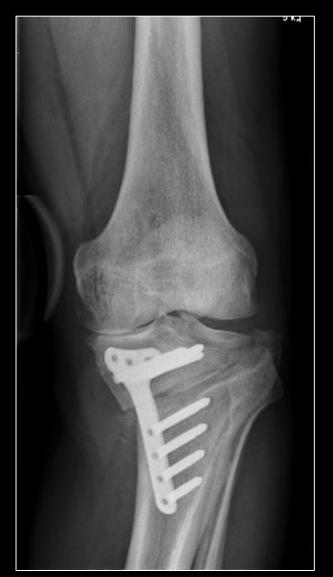

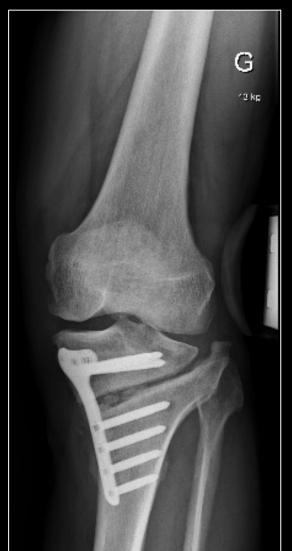

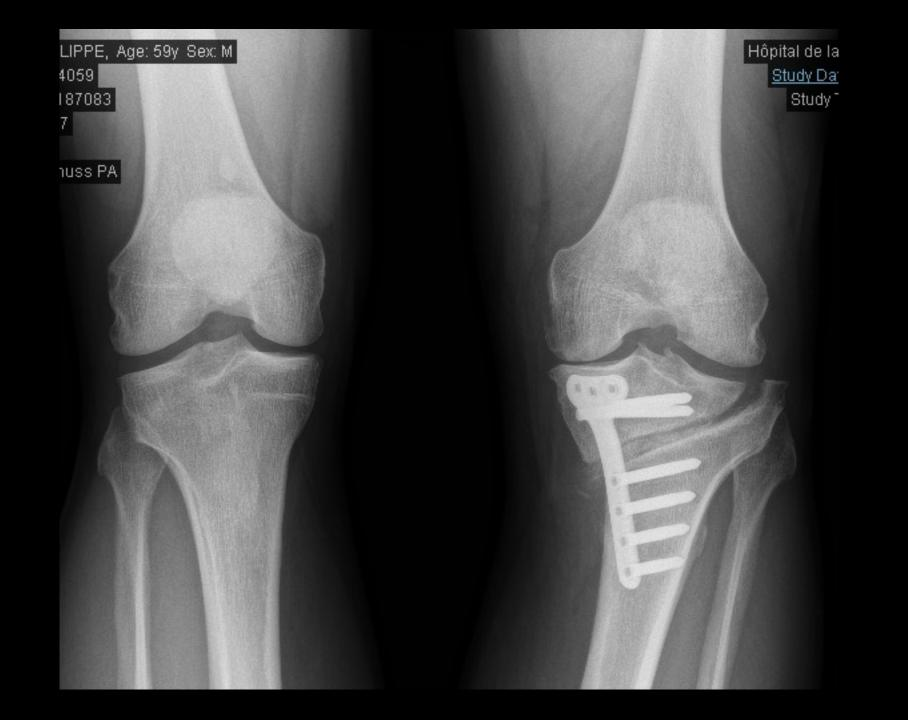

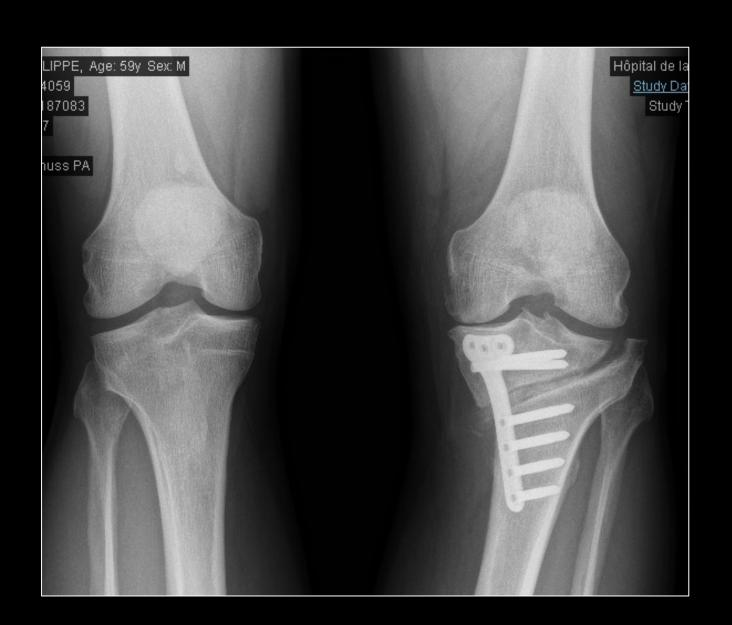

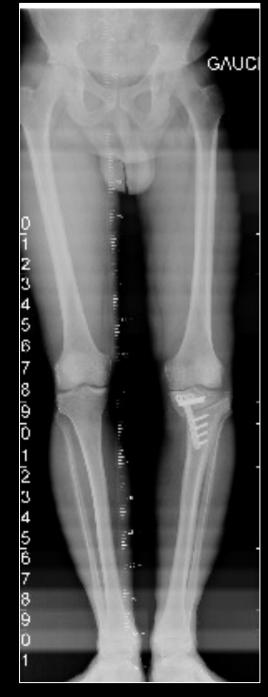

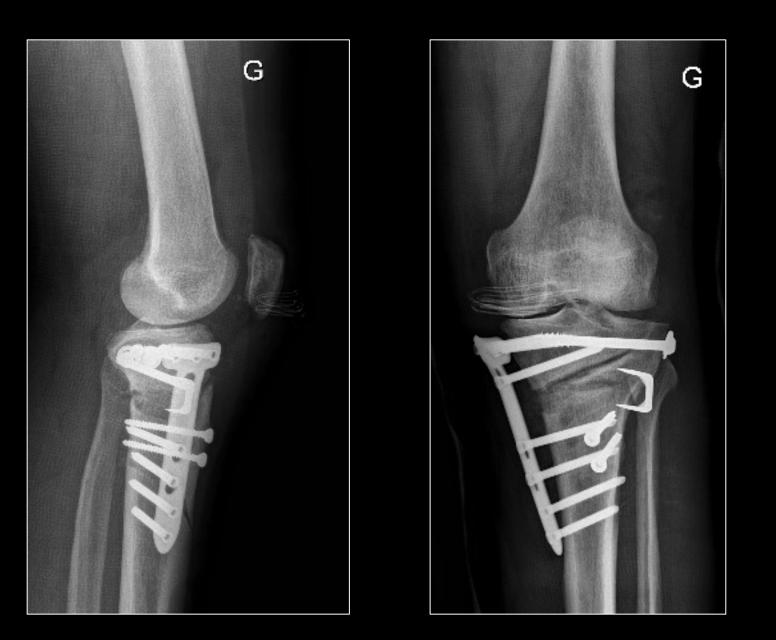

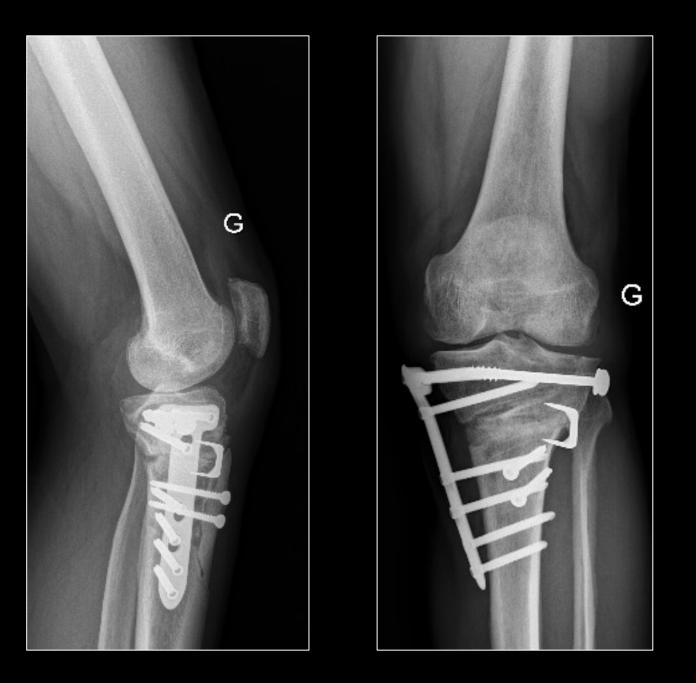

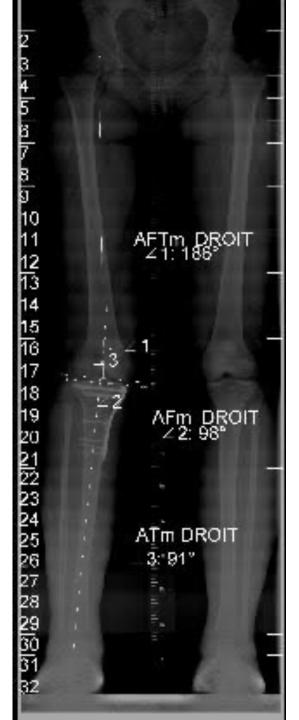

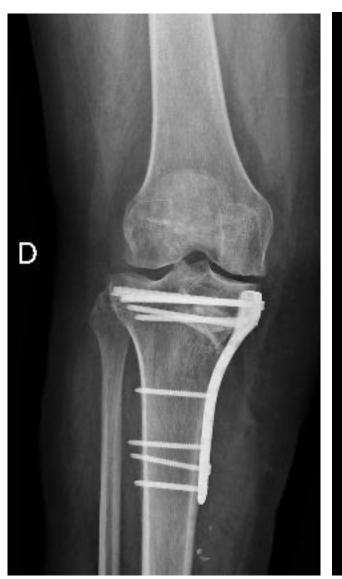

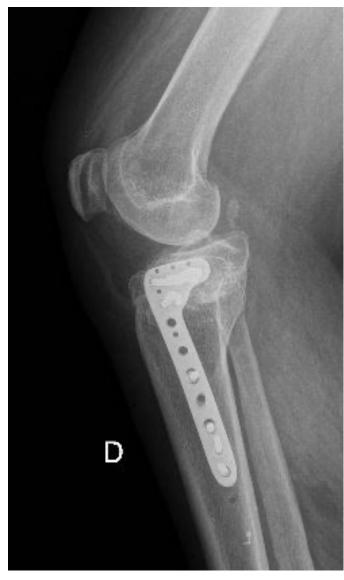

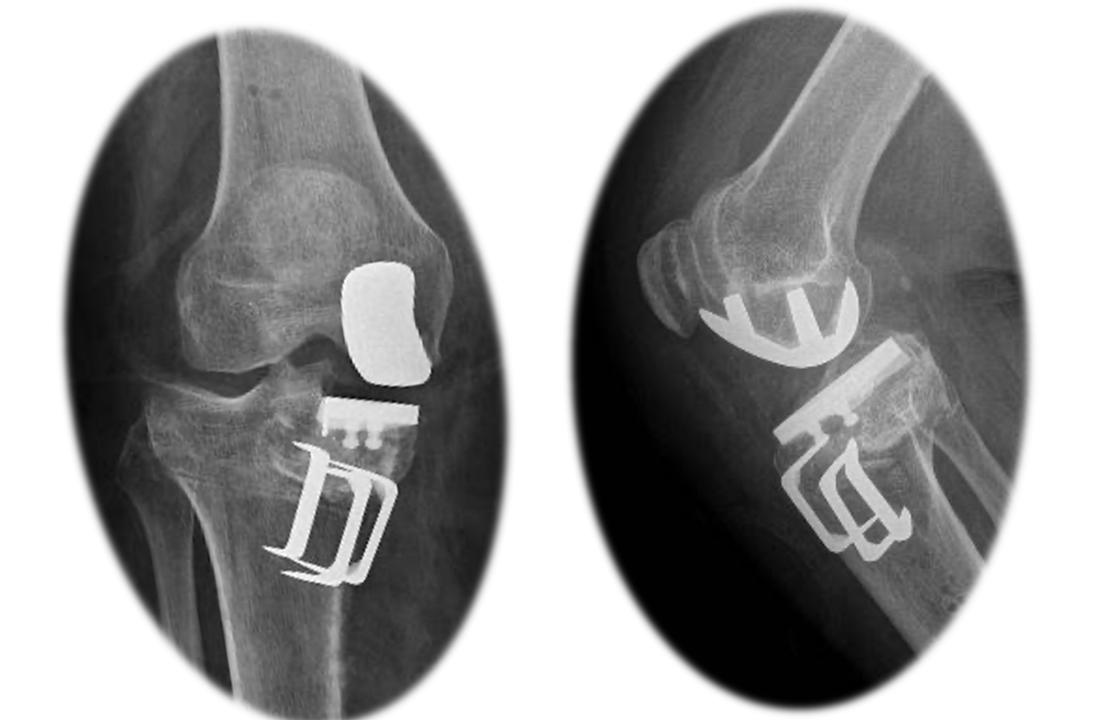

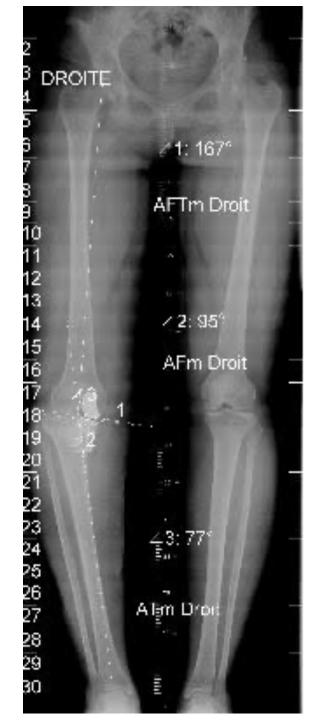

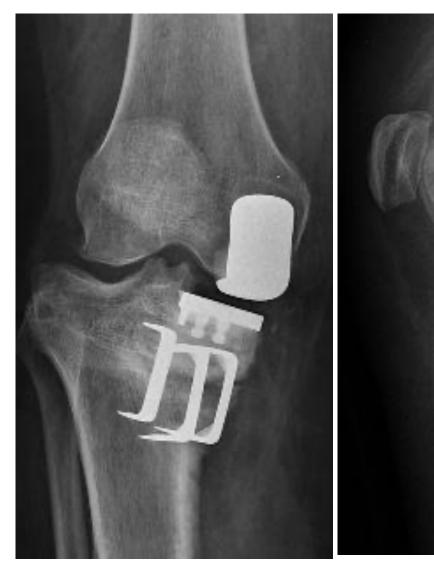

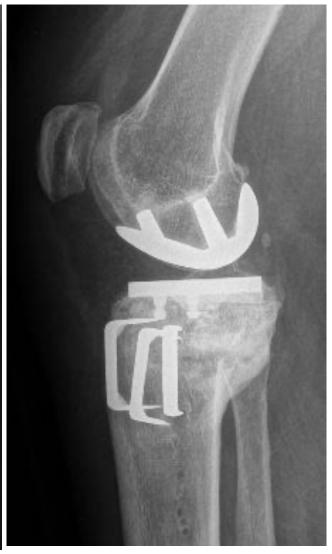

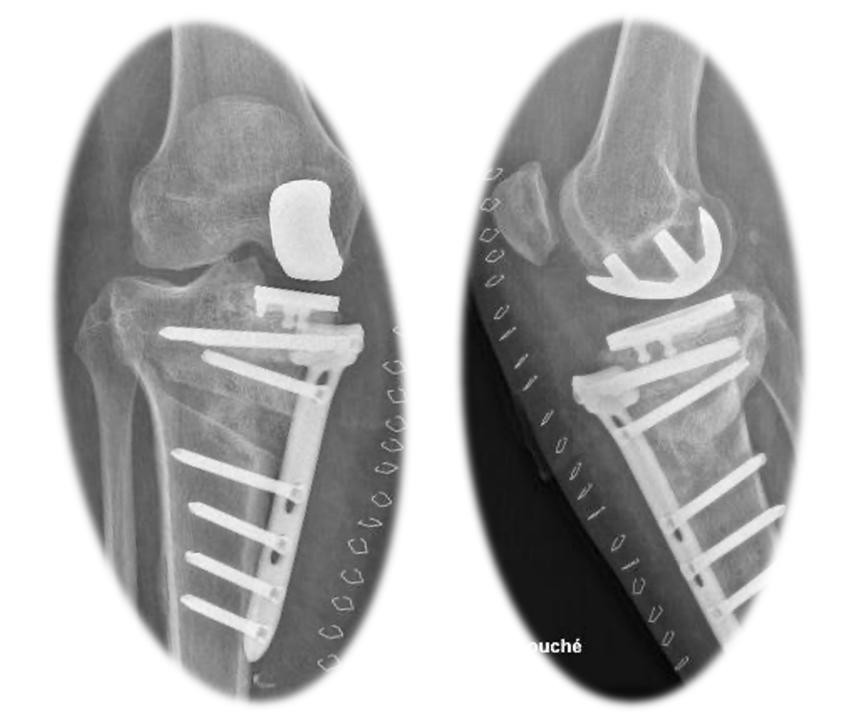









# Thank you

sebastien.lustig@gmail.com





